



J-GIRON – P -FAJADET

F, 65 ans

Douleurs costales gauches ...

et voussure palpée ...

depuis ...des mois ...







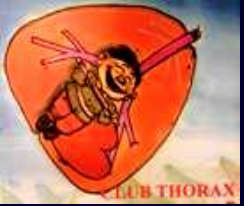

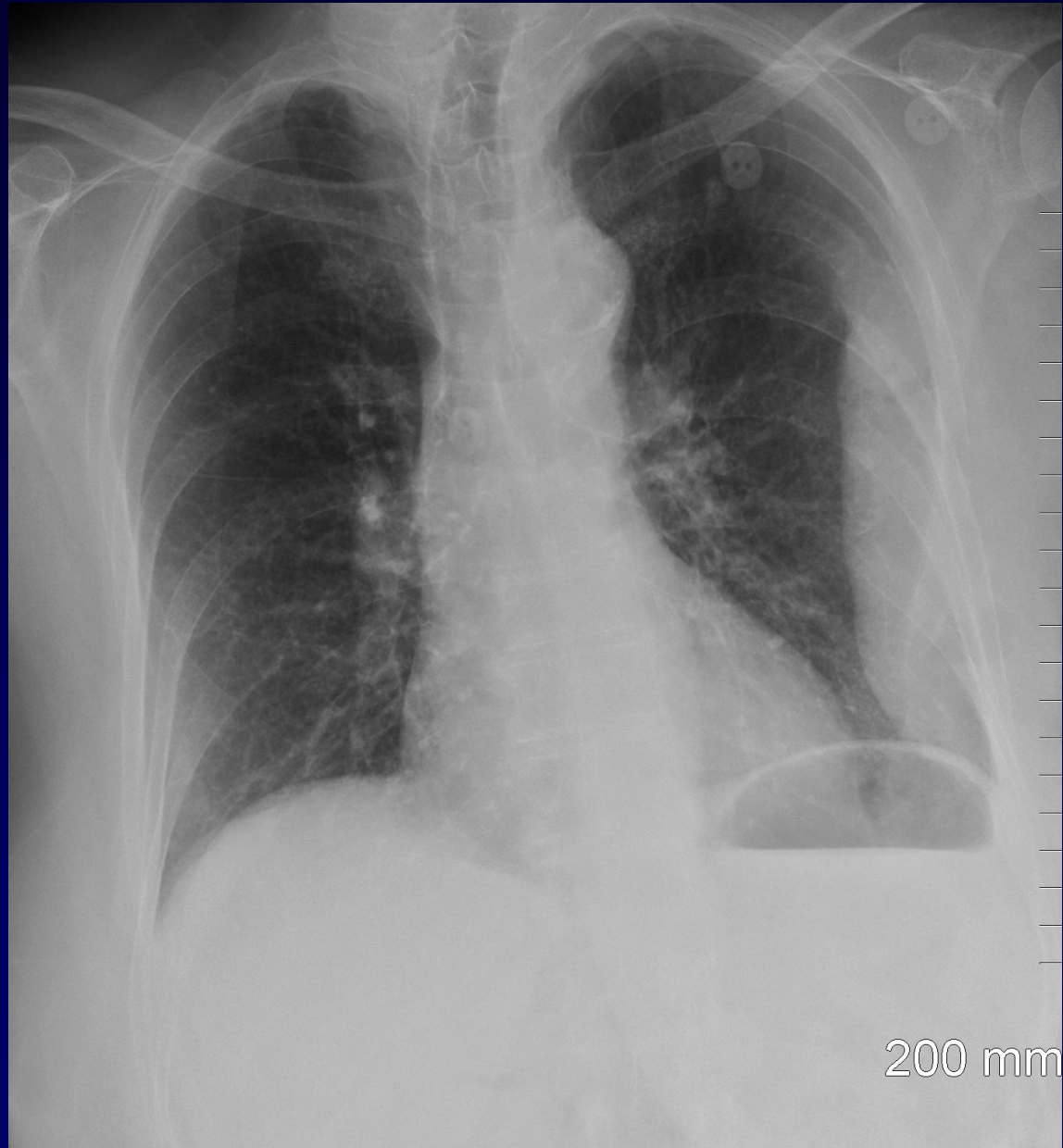

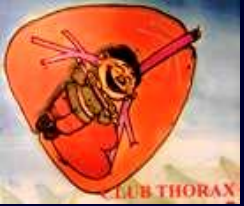

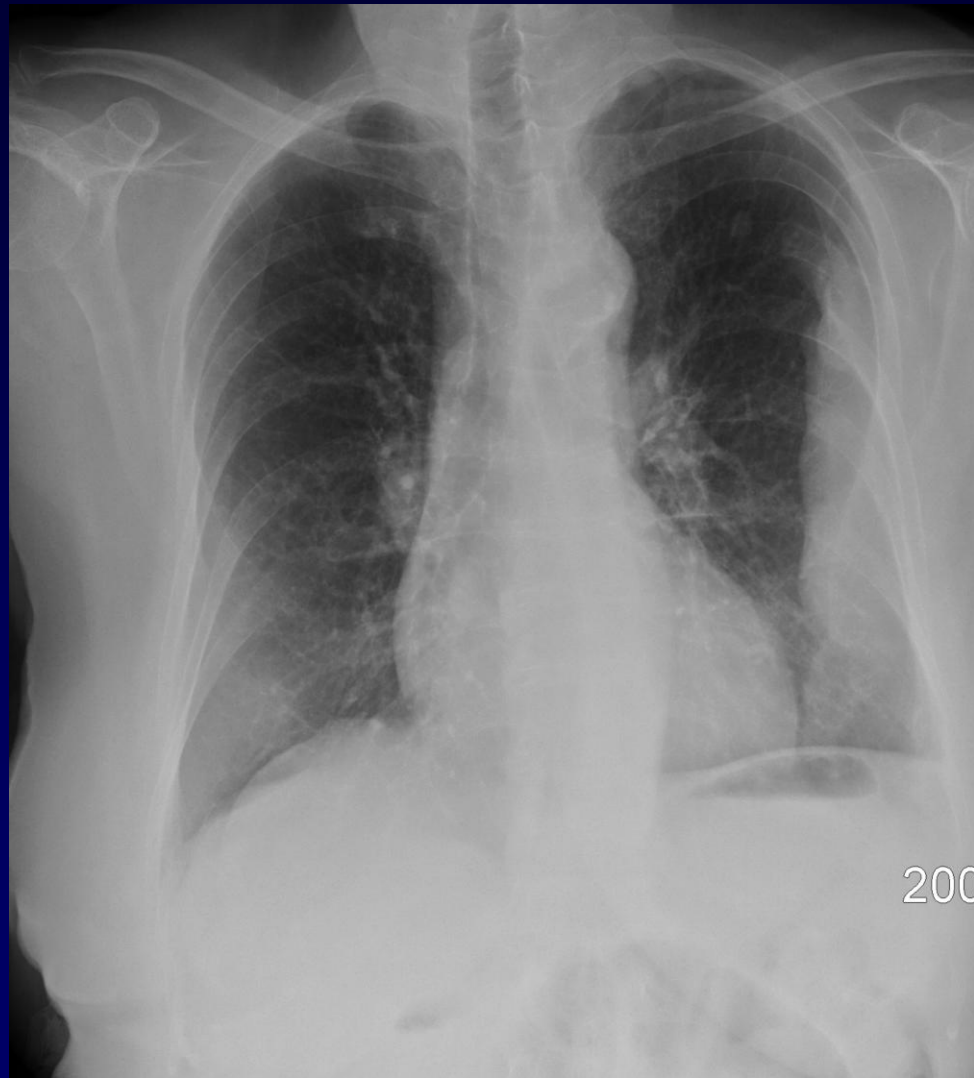

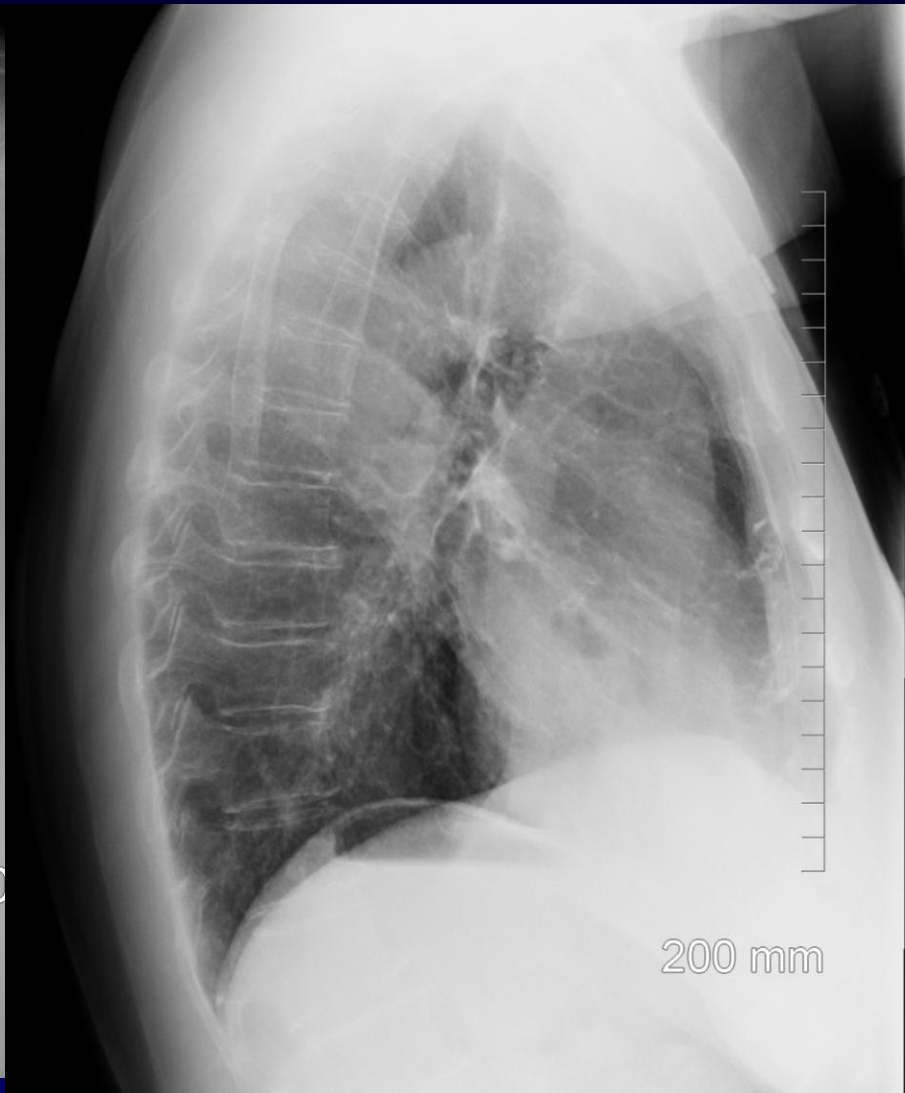

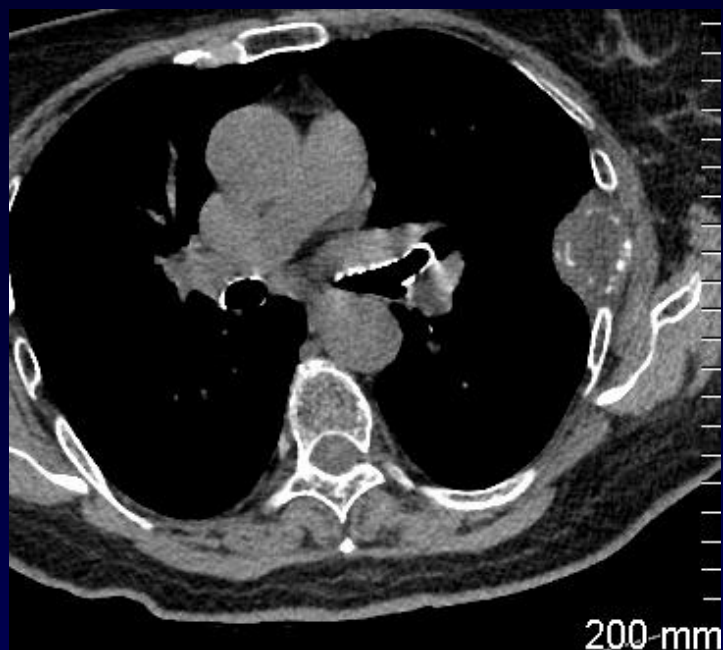

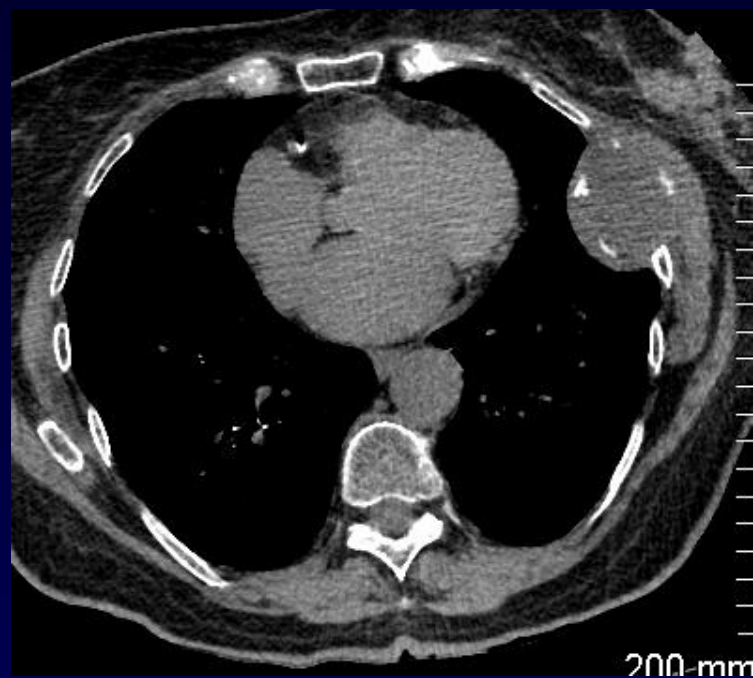

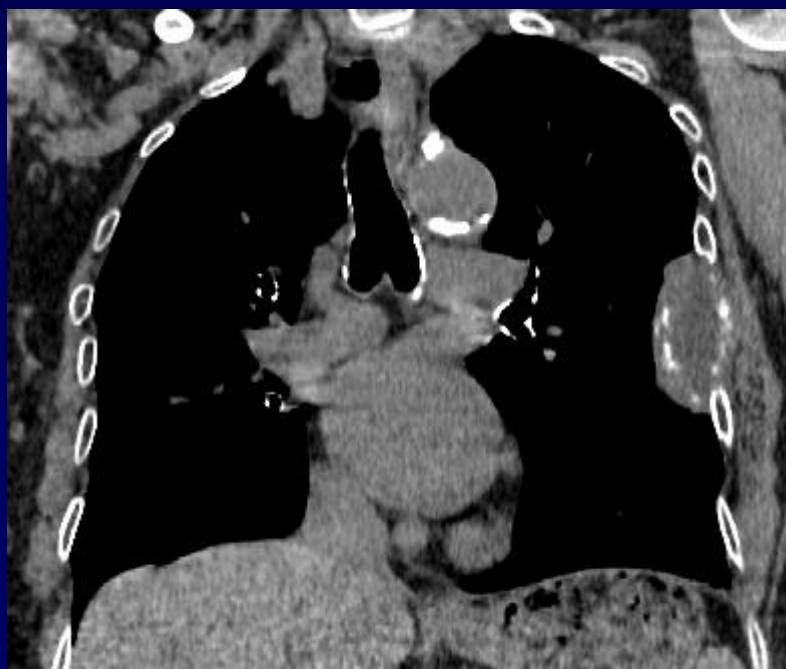

Densité :10
-15 UH

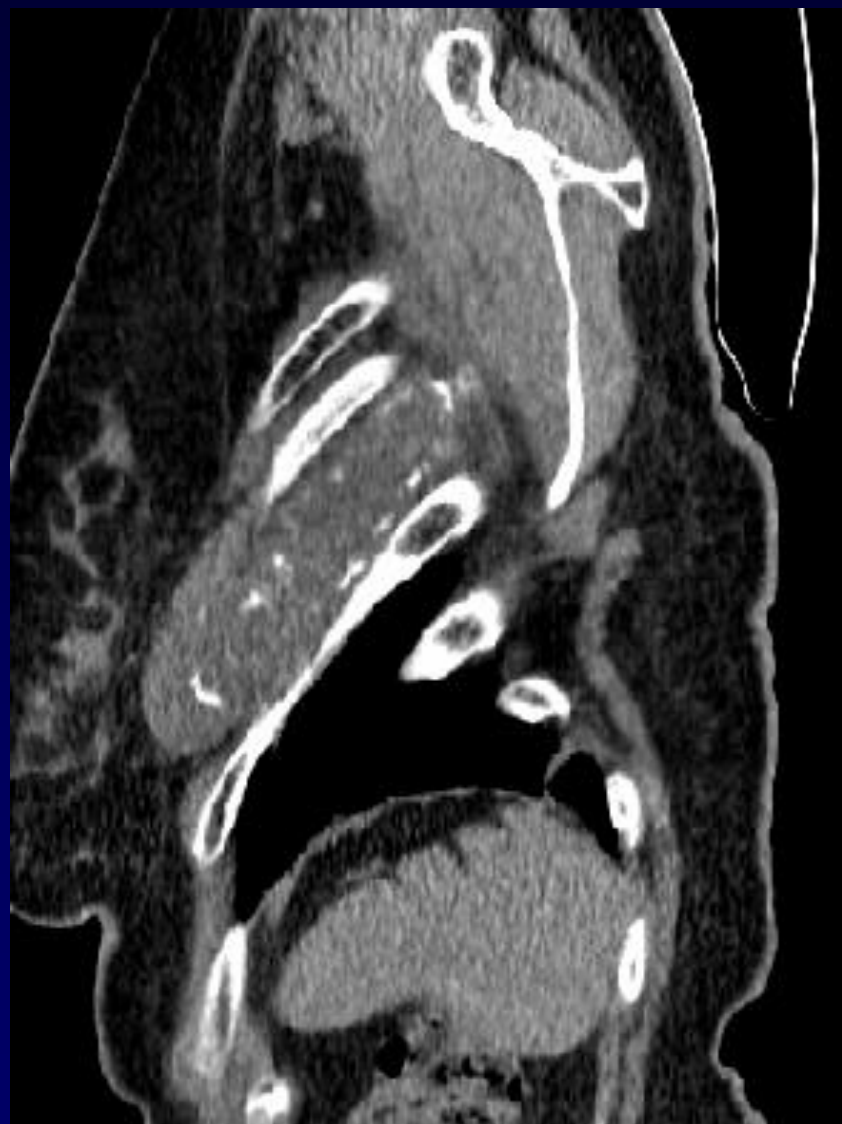

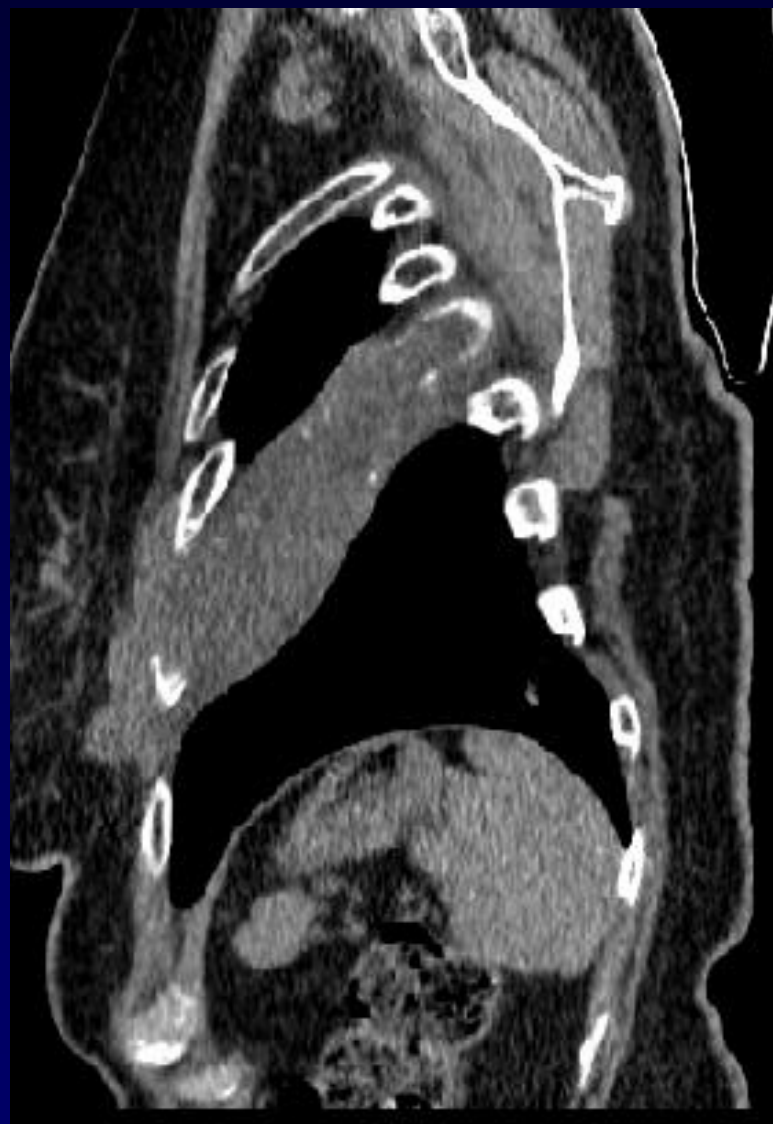

Diagnostic ?



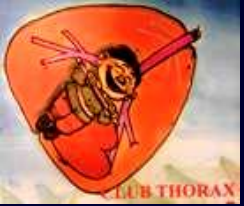

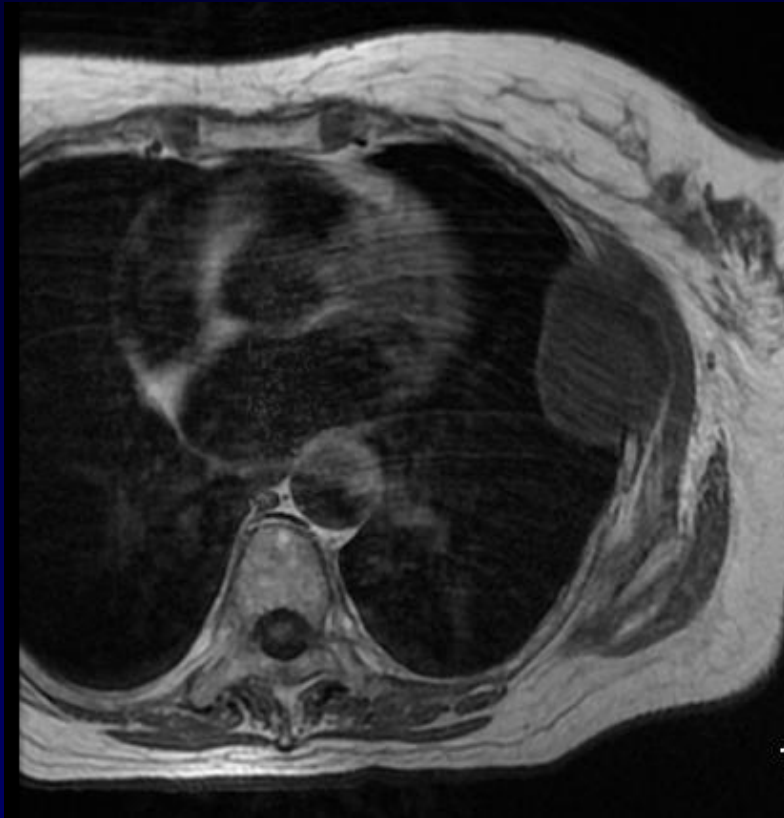

IRM T1 T2





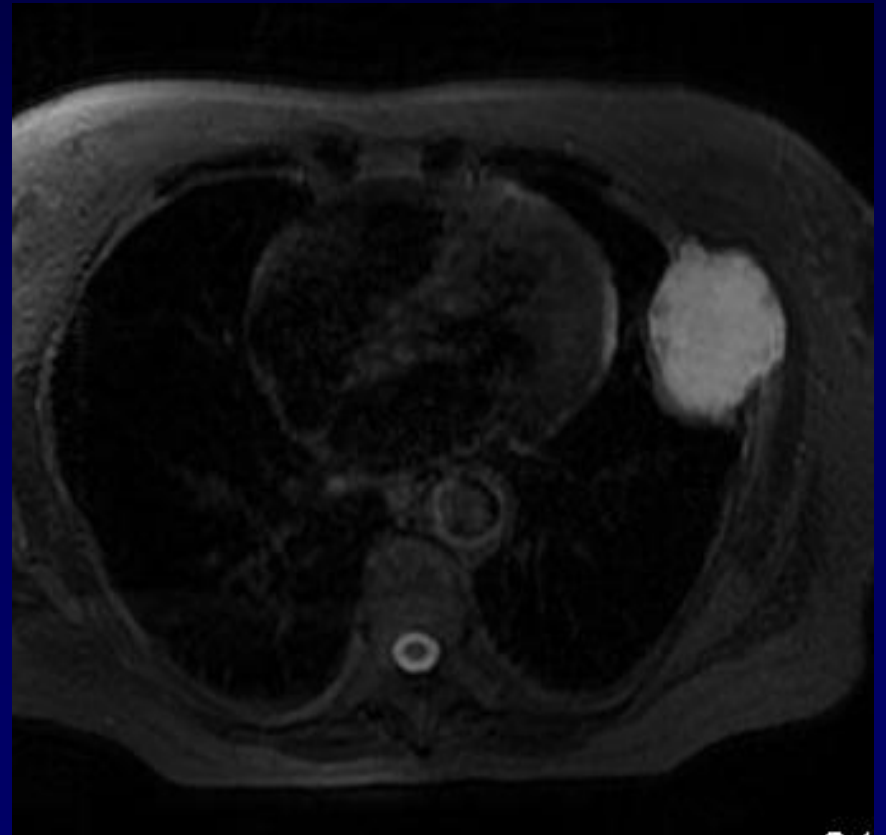

DIAGNOSTIC :

PBT (facile)

Demandée par chirurgien

CHONDROSARCOME (bas grade)

CHIRURGIE PARIETALE LARGE